Schädel-Knochen

Dr. Abidin Geles

Schädel (Cranium):







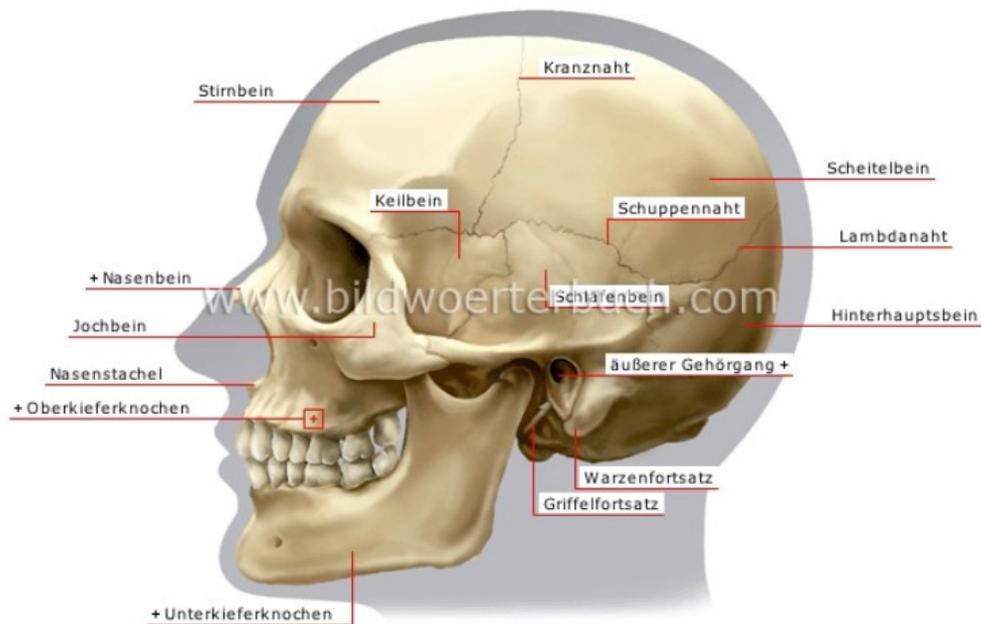

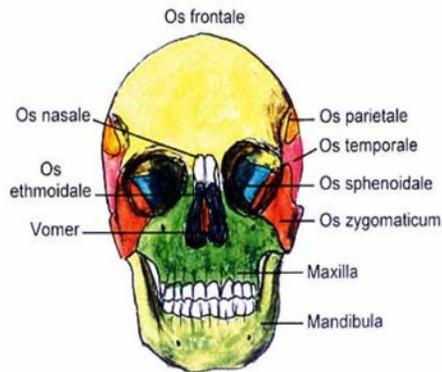

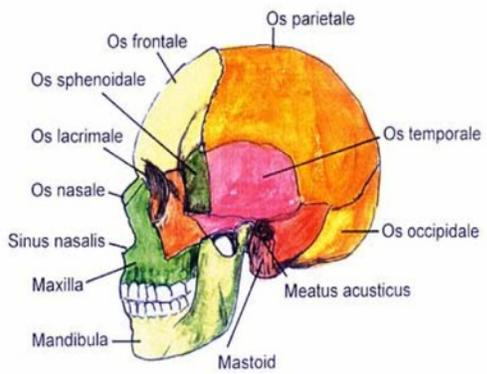

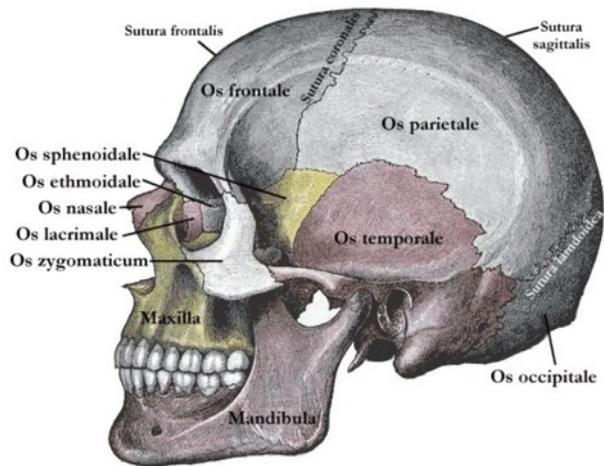

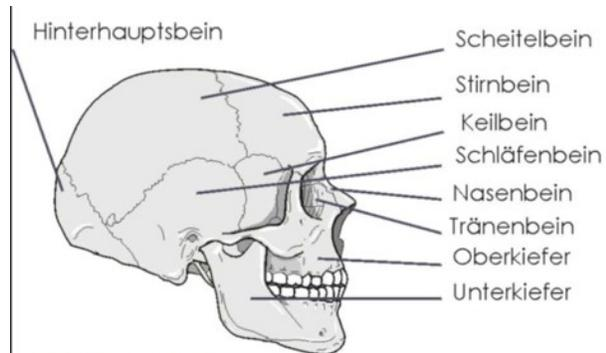

Milchgebiss: 2 Schneidezähne, 1 Eckzahn, 2 Milchmahlzähne
Dauergebiss: 2 Schneidez., 1 Eckz., 2 Vormahlz., 3 Mahlz.

W. Orlow (1999)

