EXTREMITÄTEN

Obere Extremitäten (Schulter, Arm, Hand)

Clavicula (Schlüsselbein)



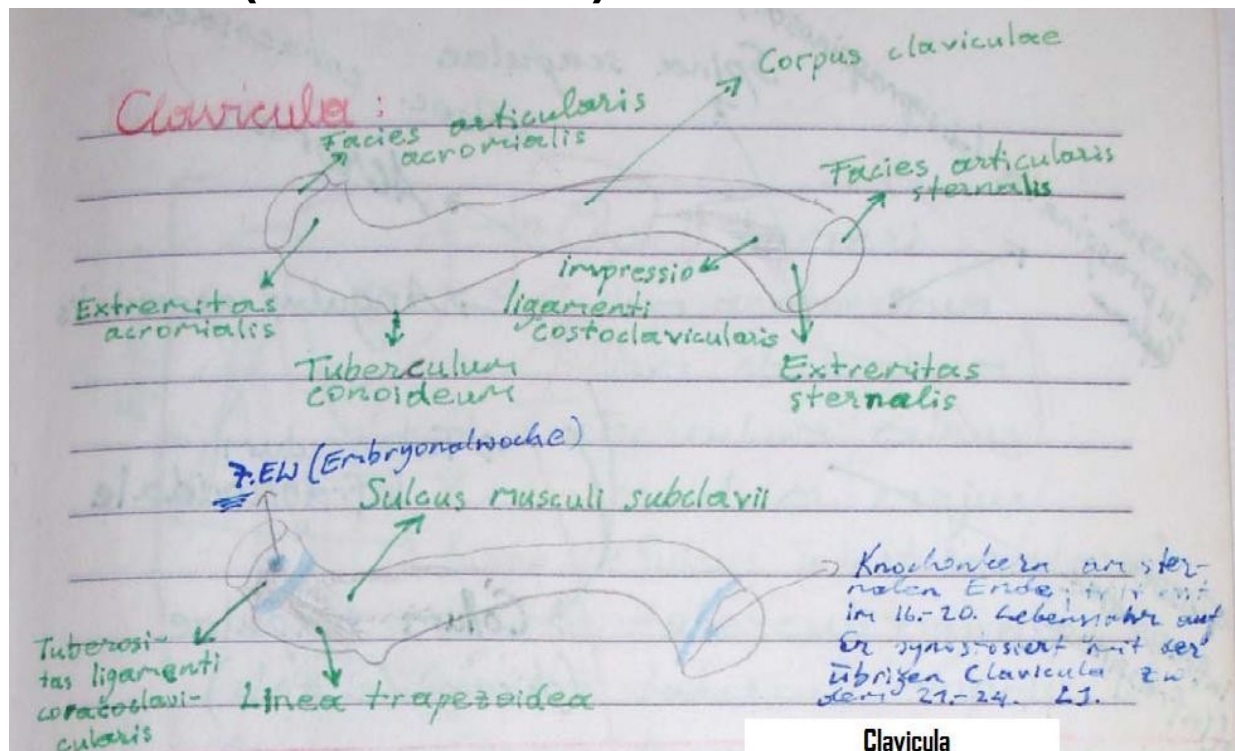

Scapula (Schulterblatt)



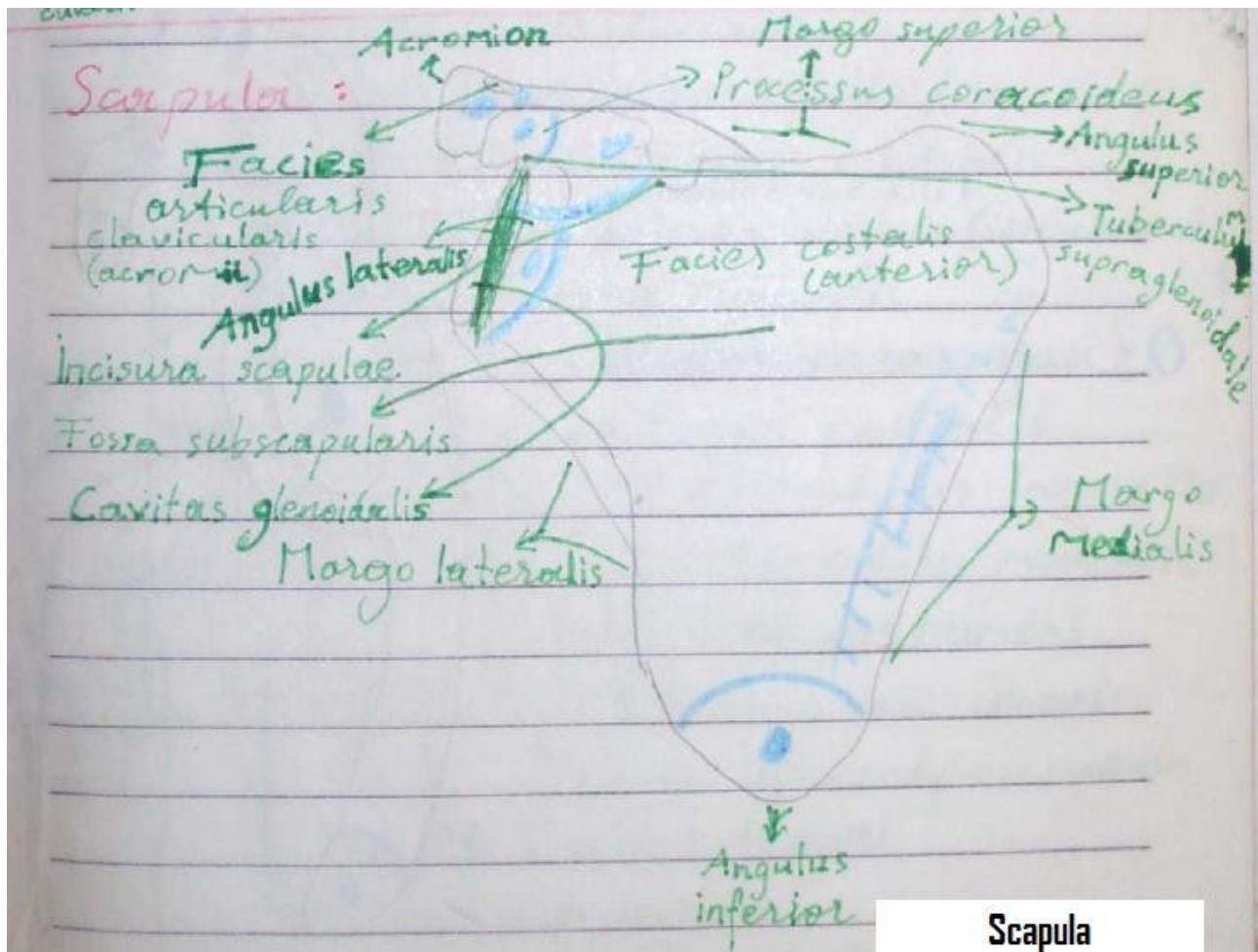

Scapula



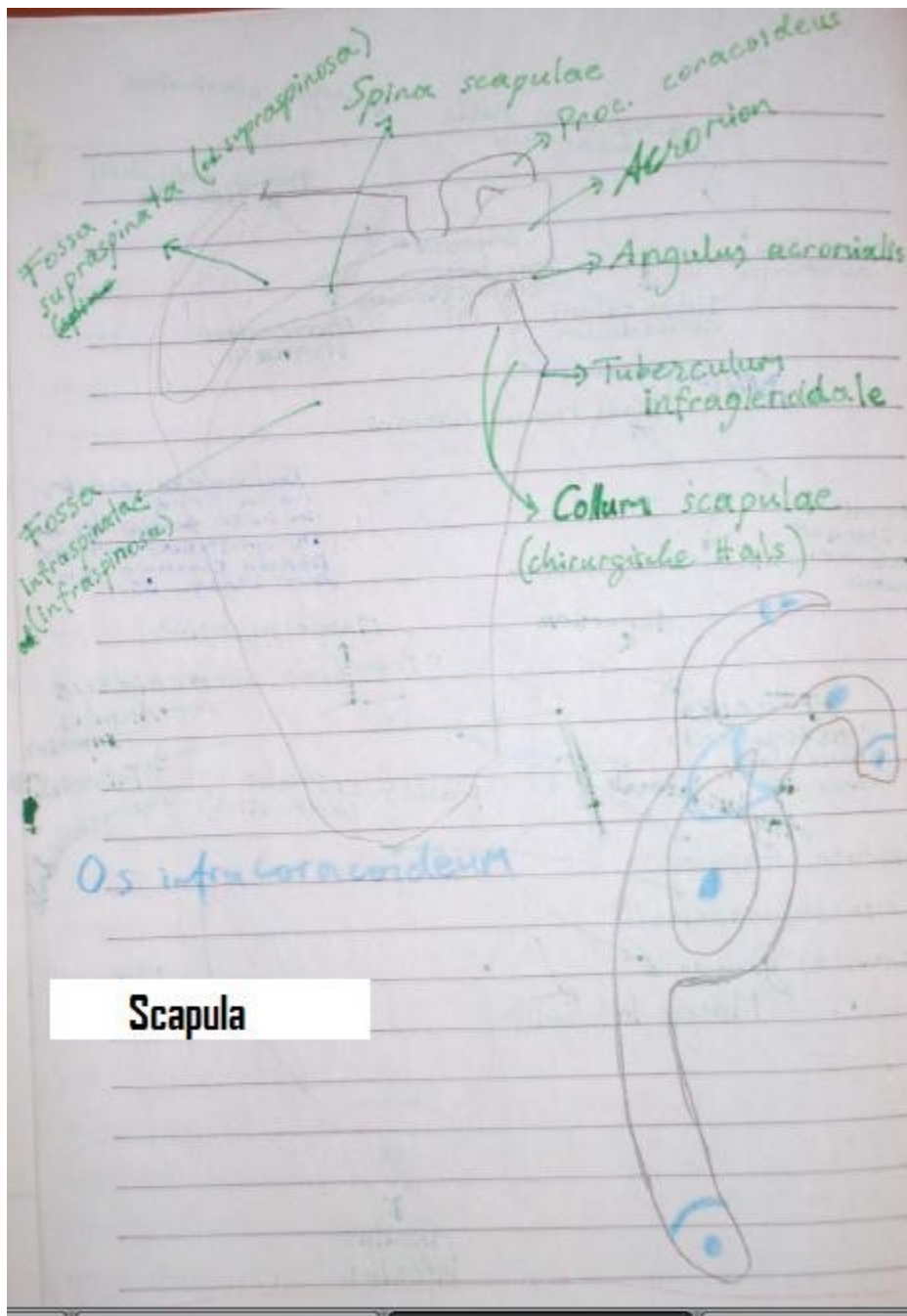

Scapula

Humerus (Oberarmknochen)

Humerus:

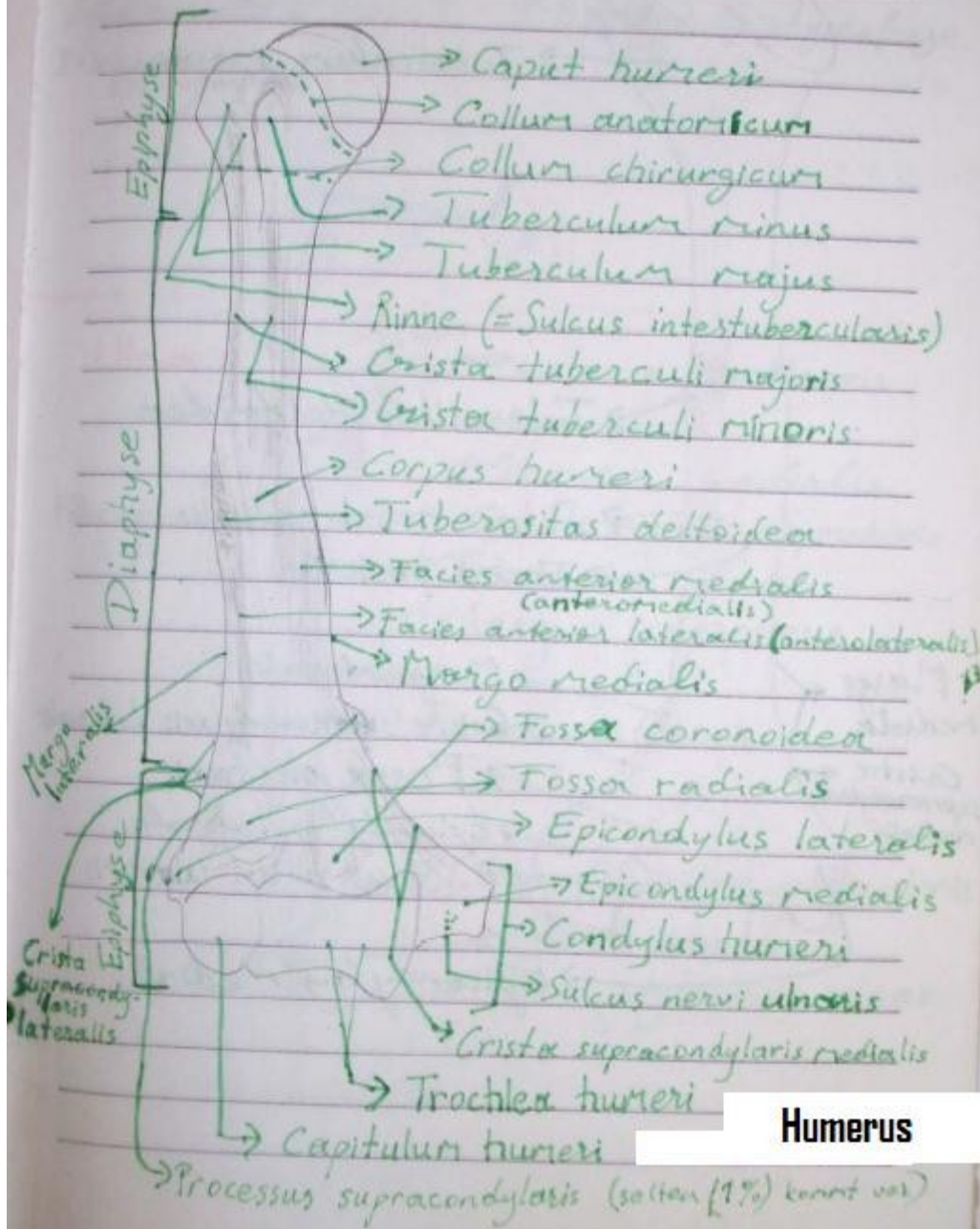

Humerus





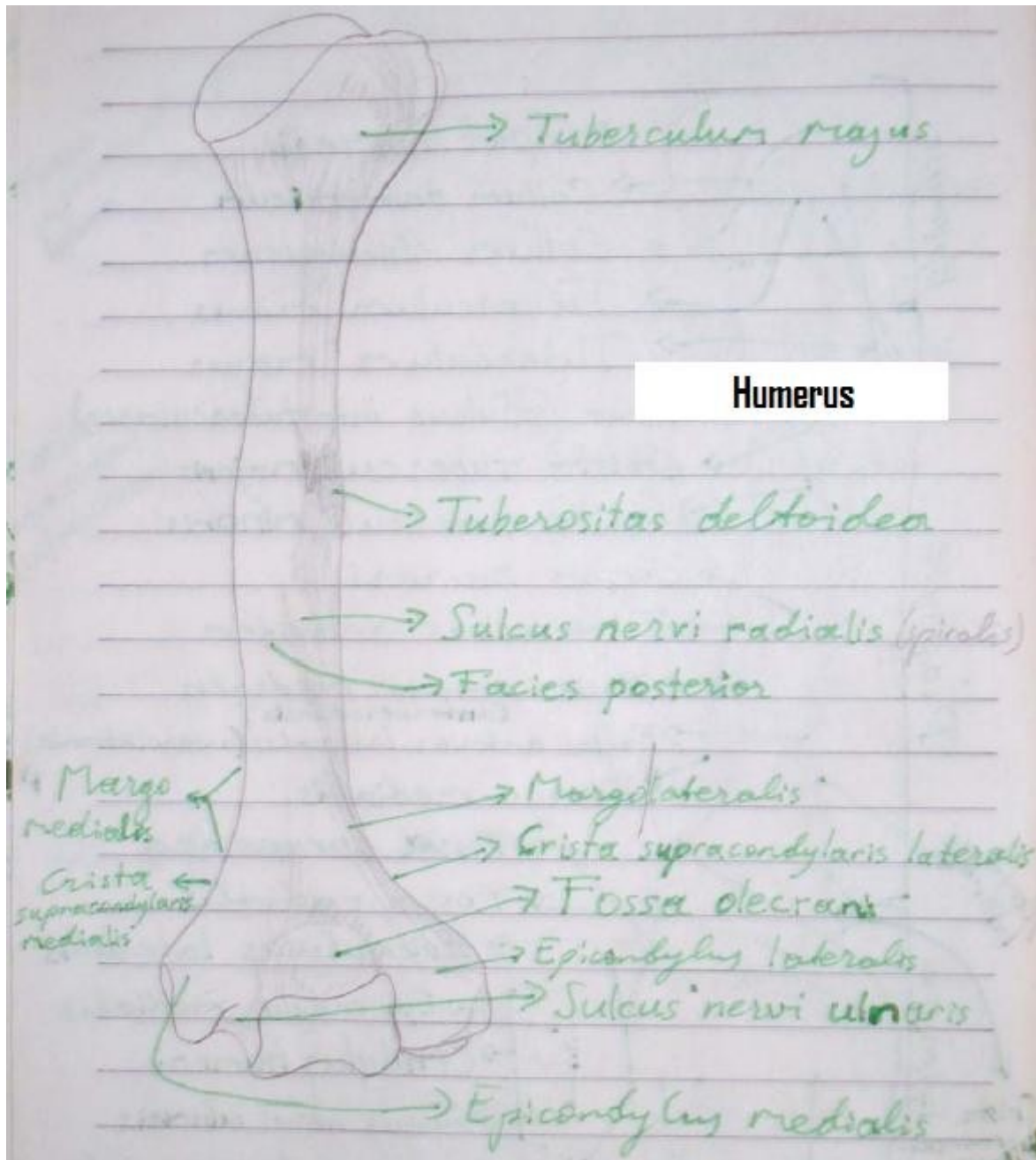

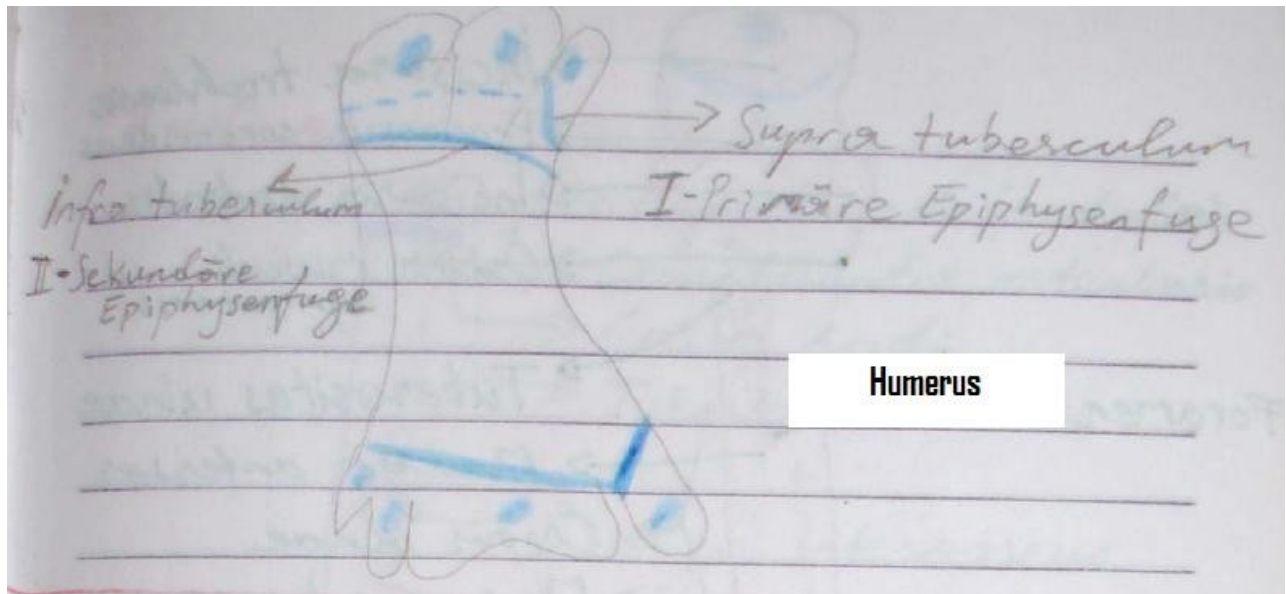

Ulna (Elle)

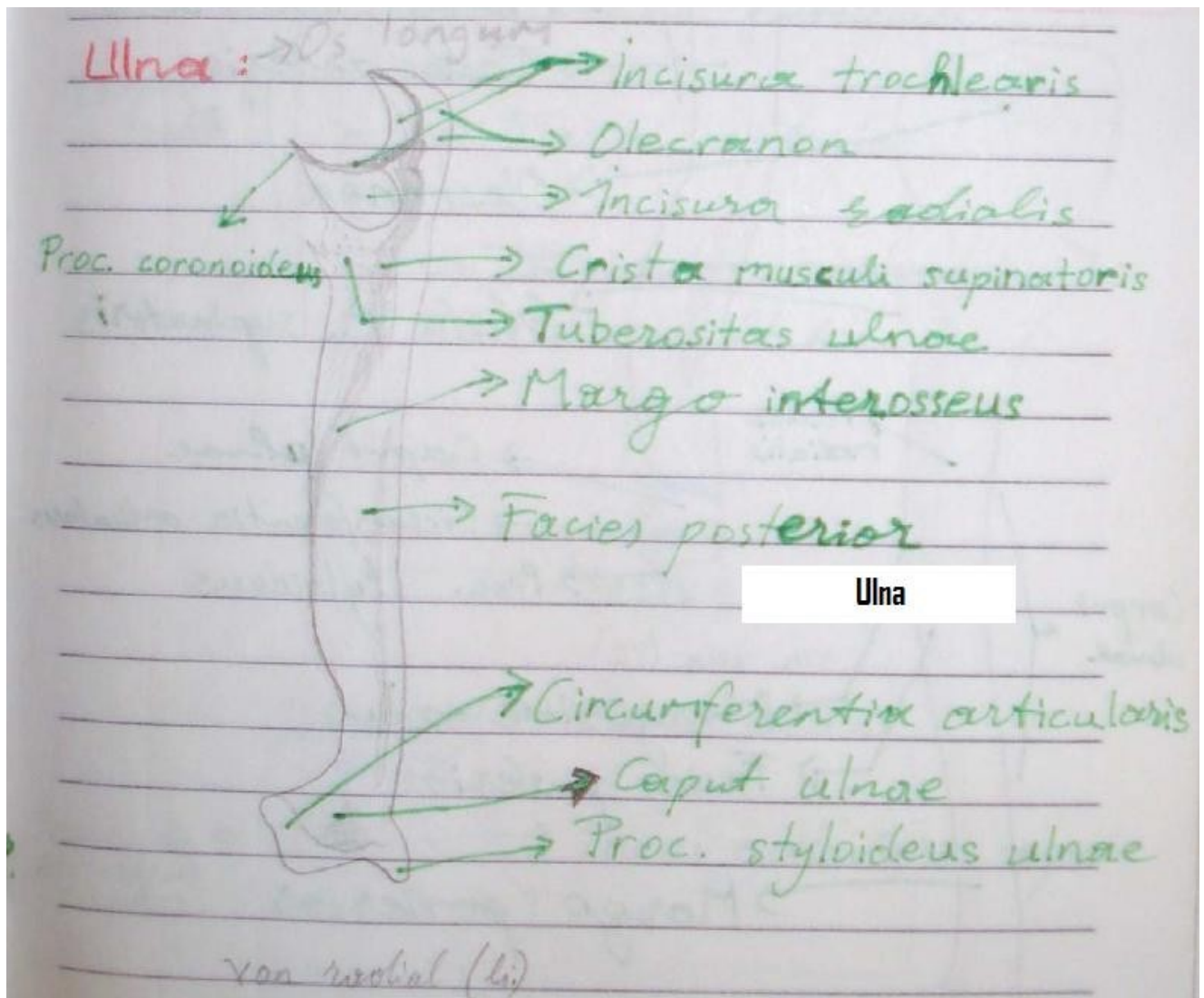

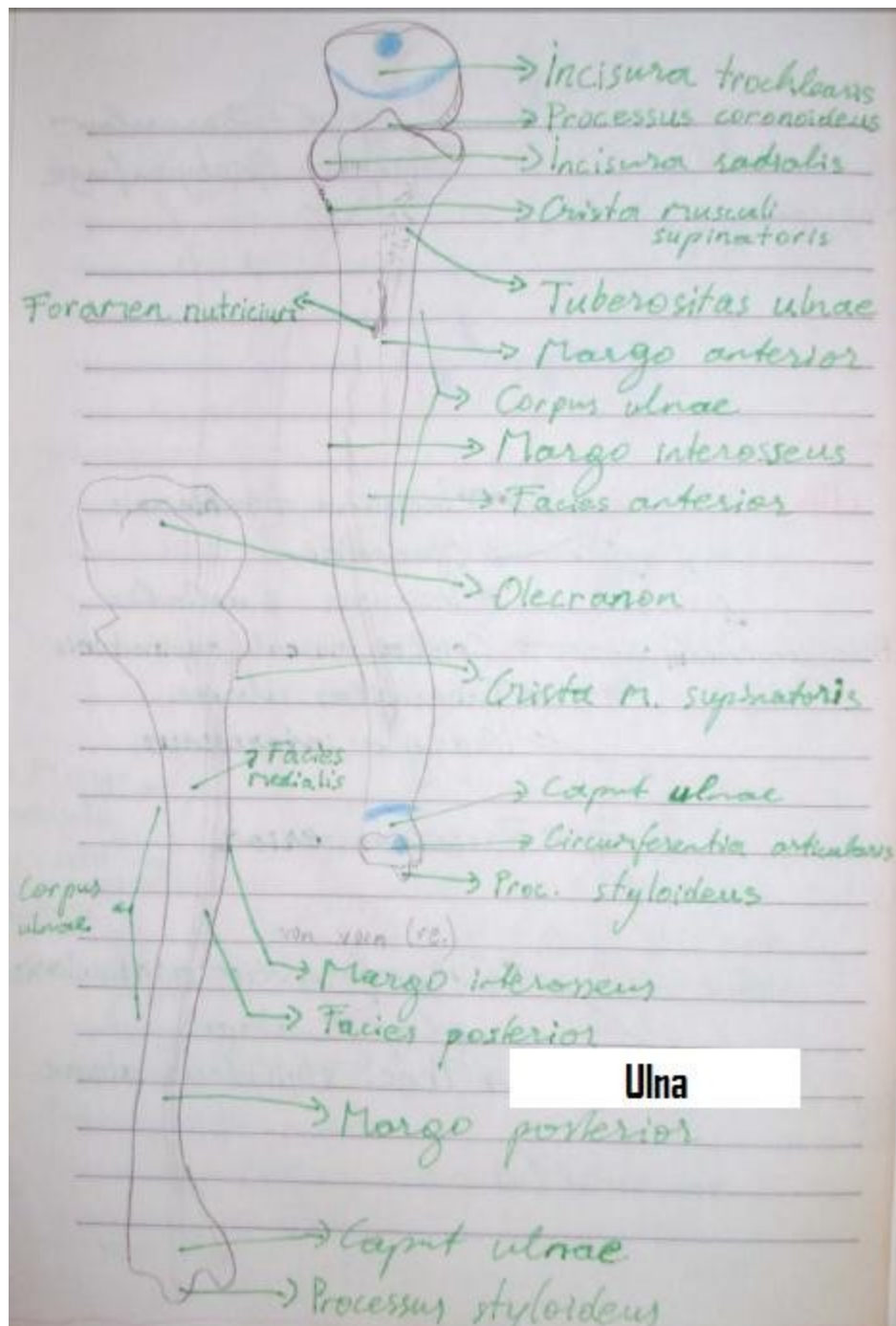

Radius (Speiche)

Radius:

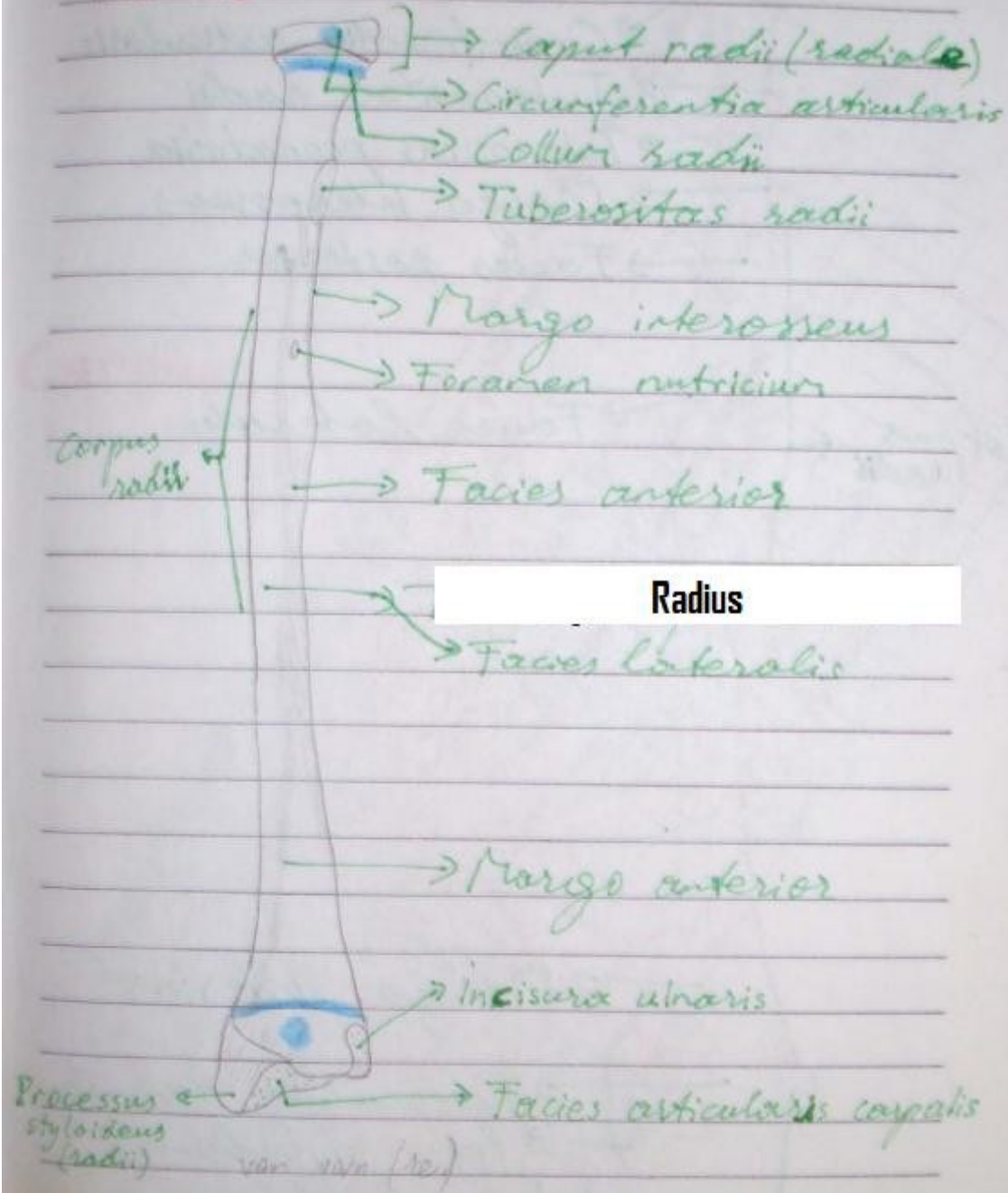

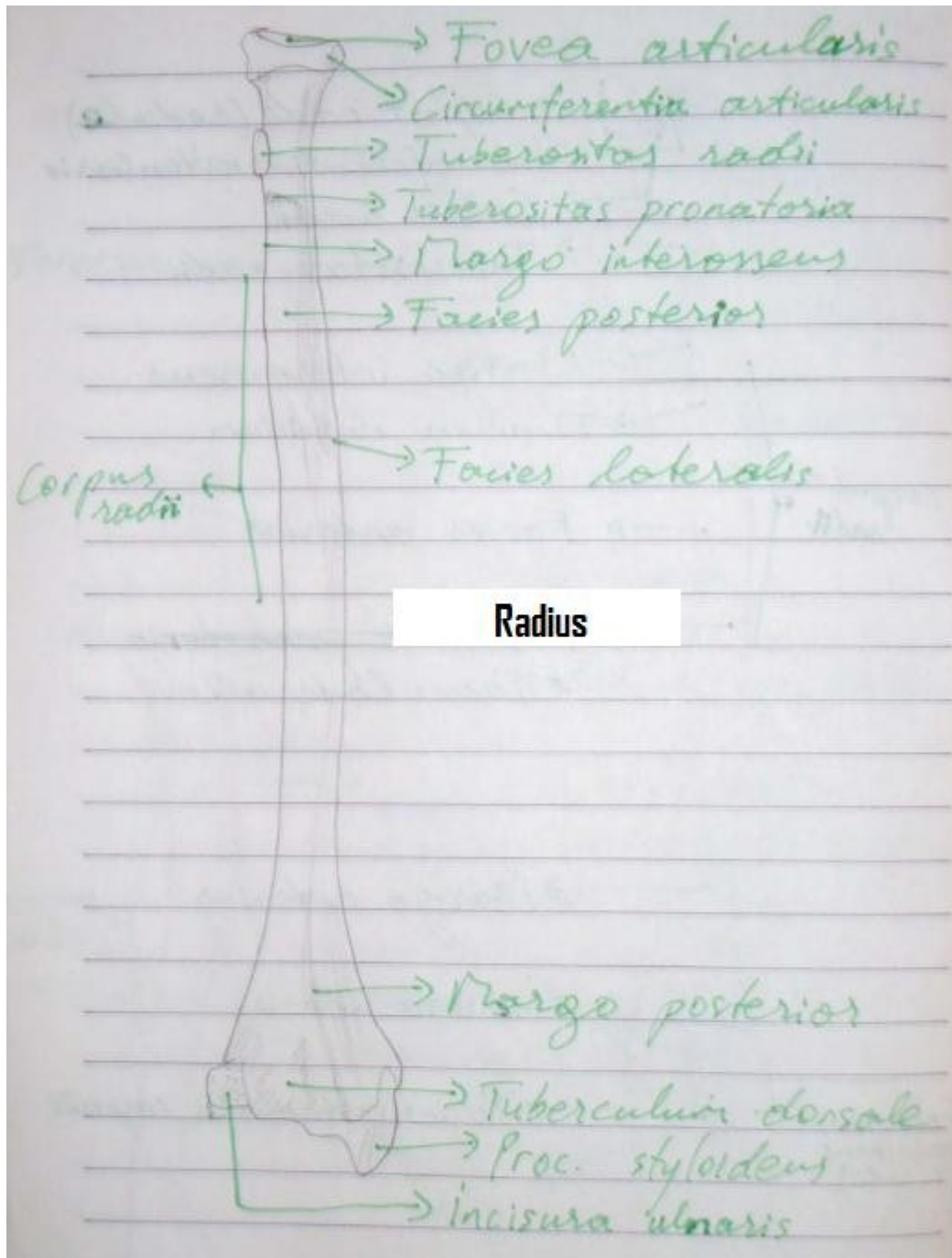

Manus (Hand)

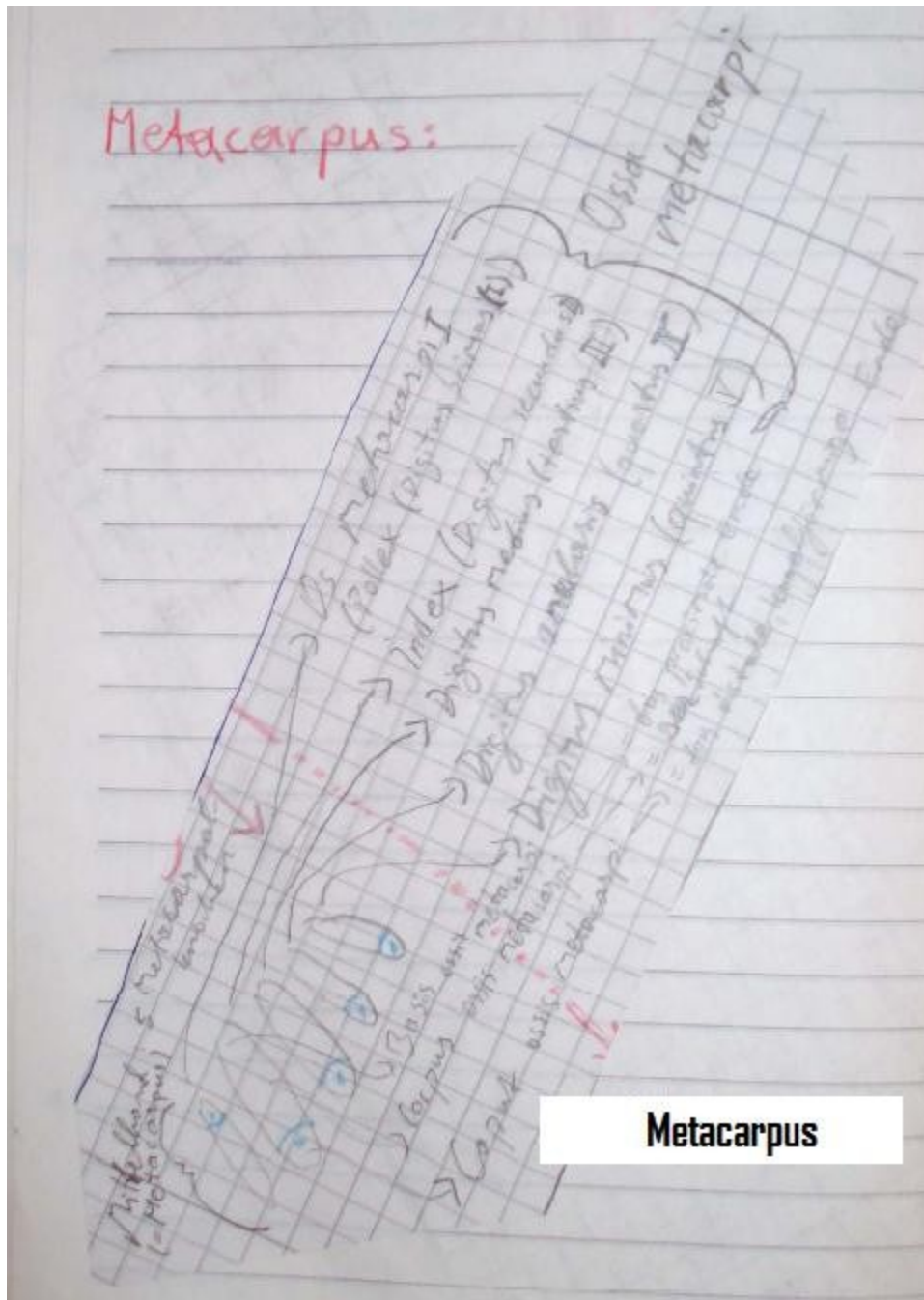

Digitus manus (Finger)



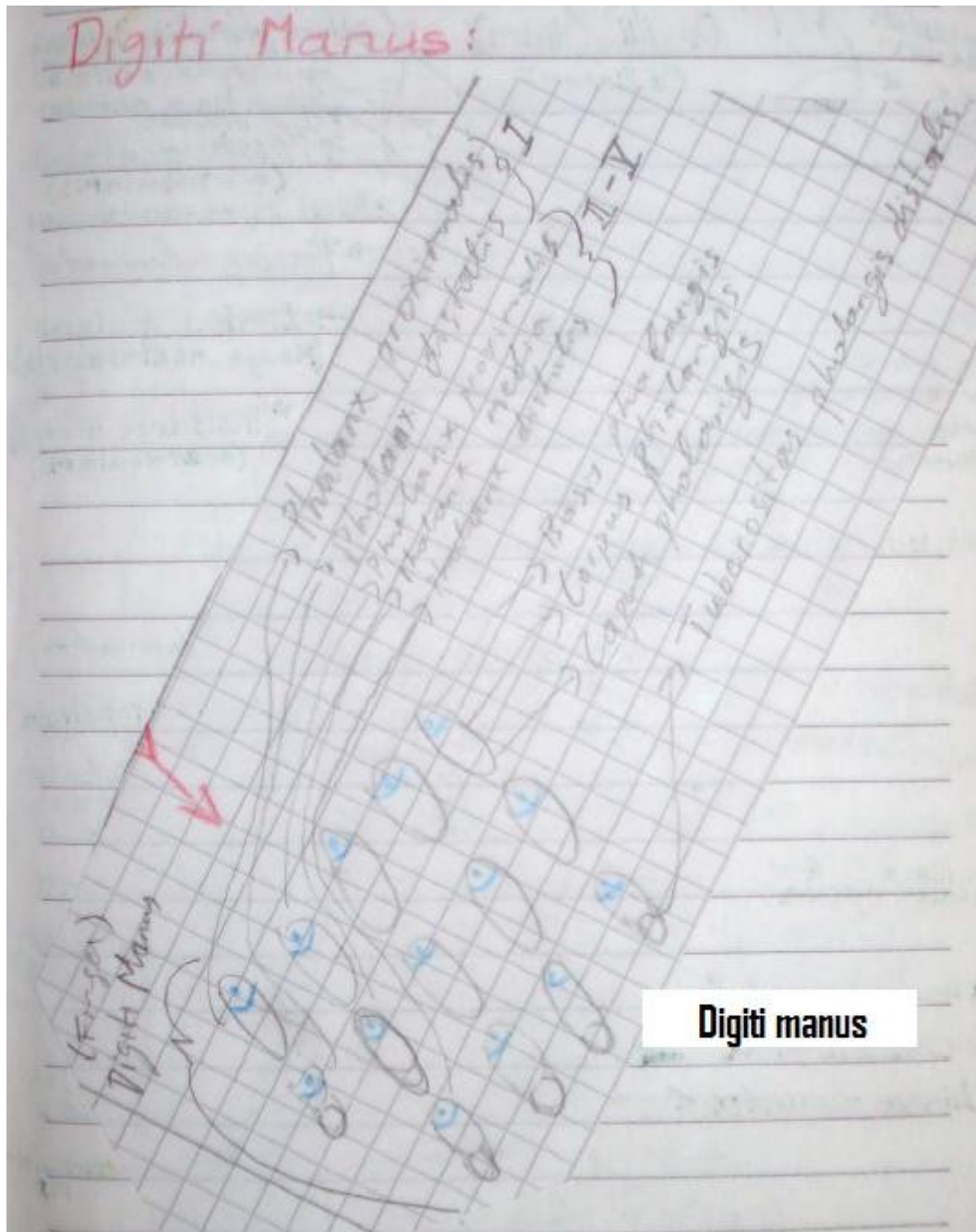

Untere Extremitäten (Hüfte, Bein, Fuß)

os coxae (Hüftbein)



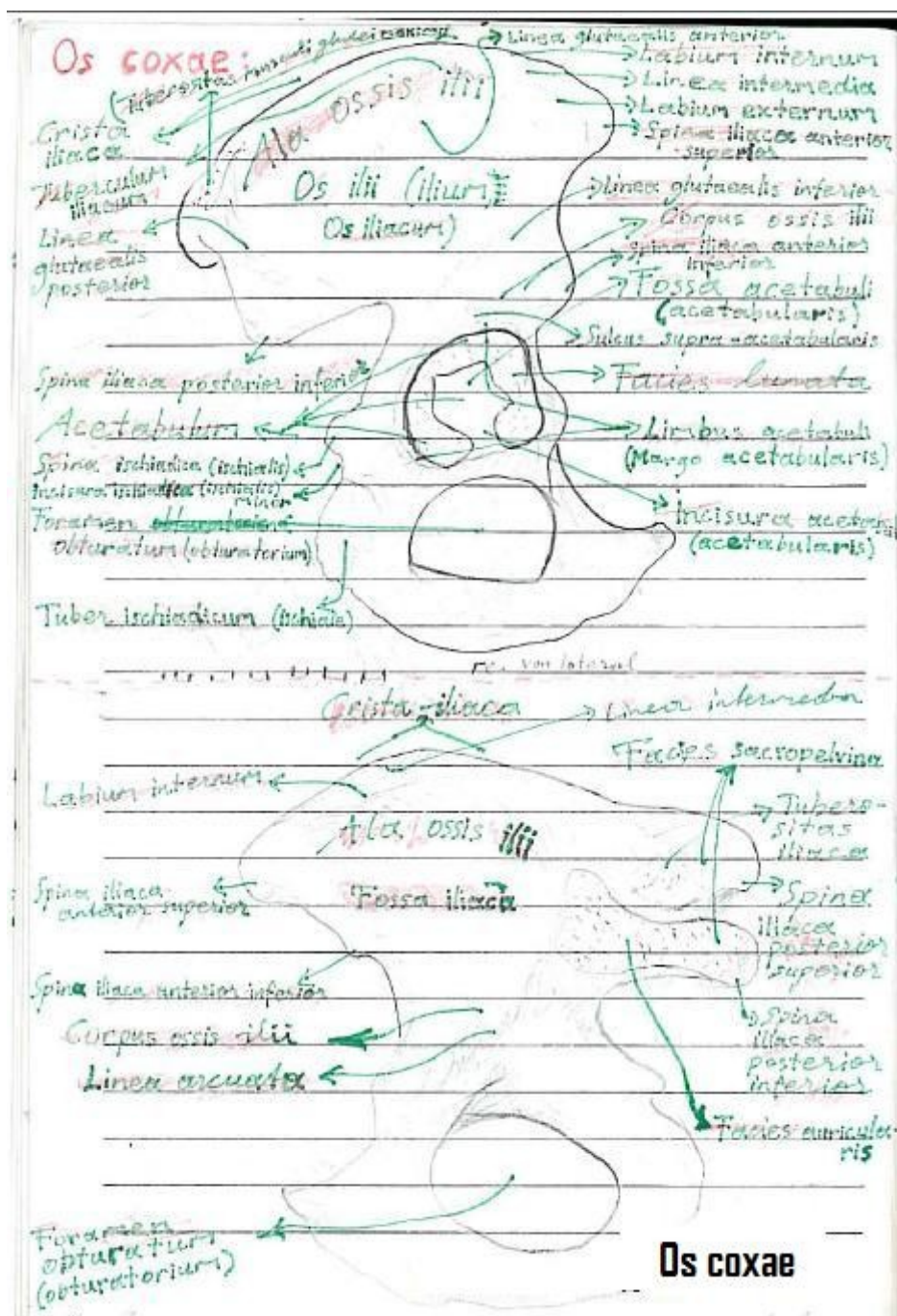

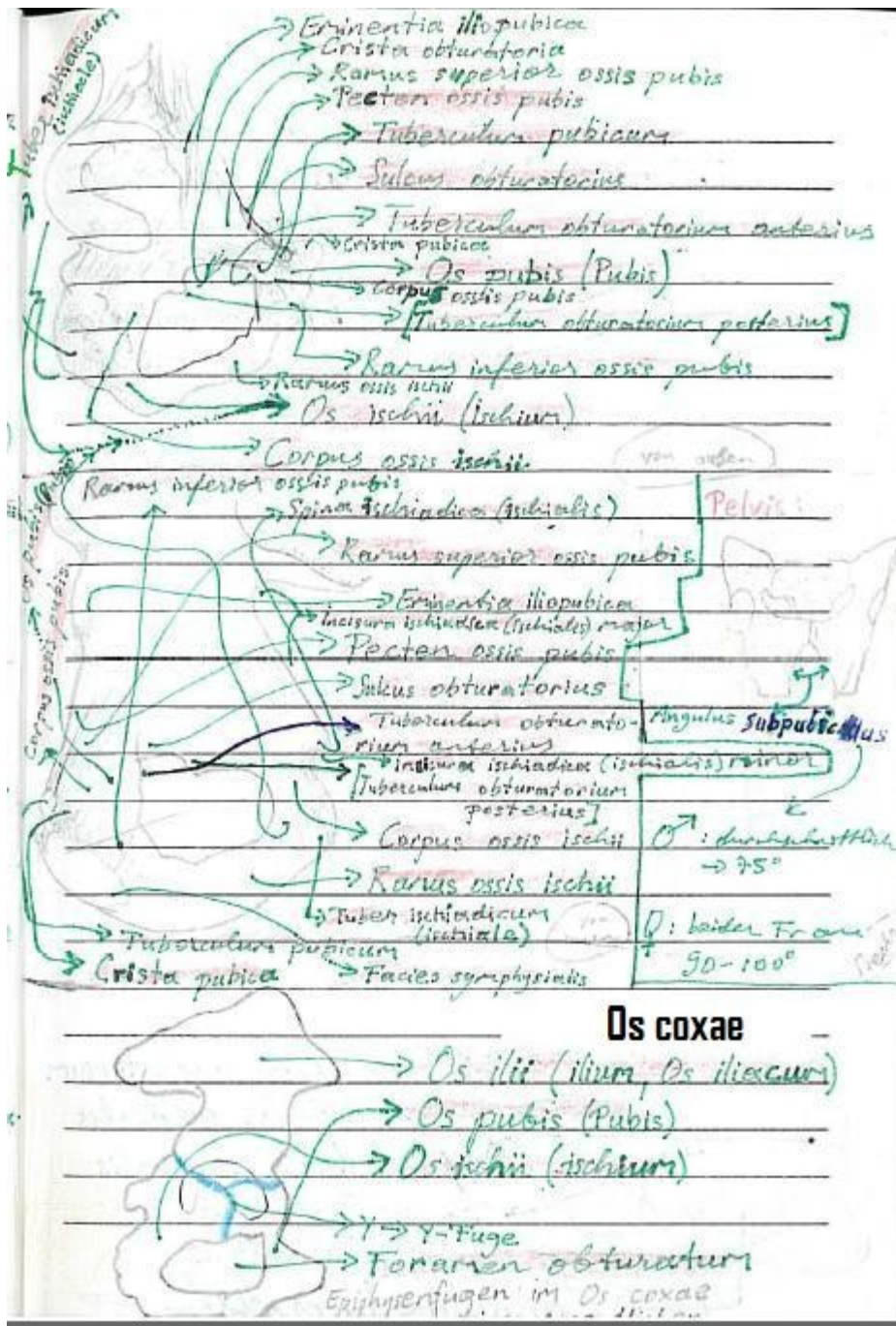

Femur (Oberschenkelknochen)

Femur:

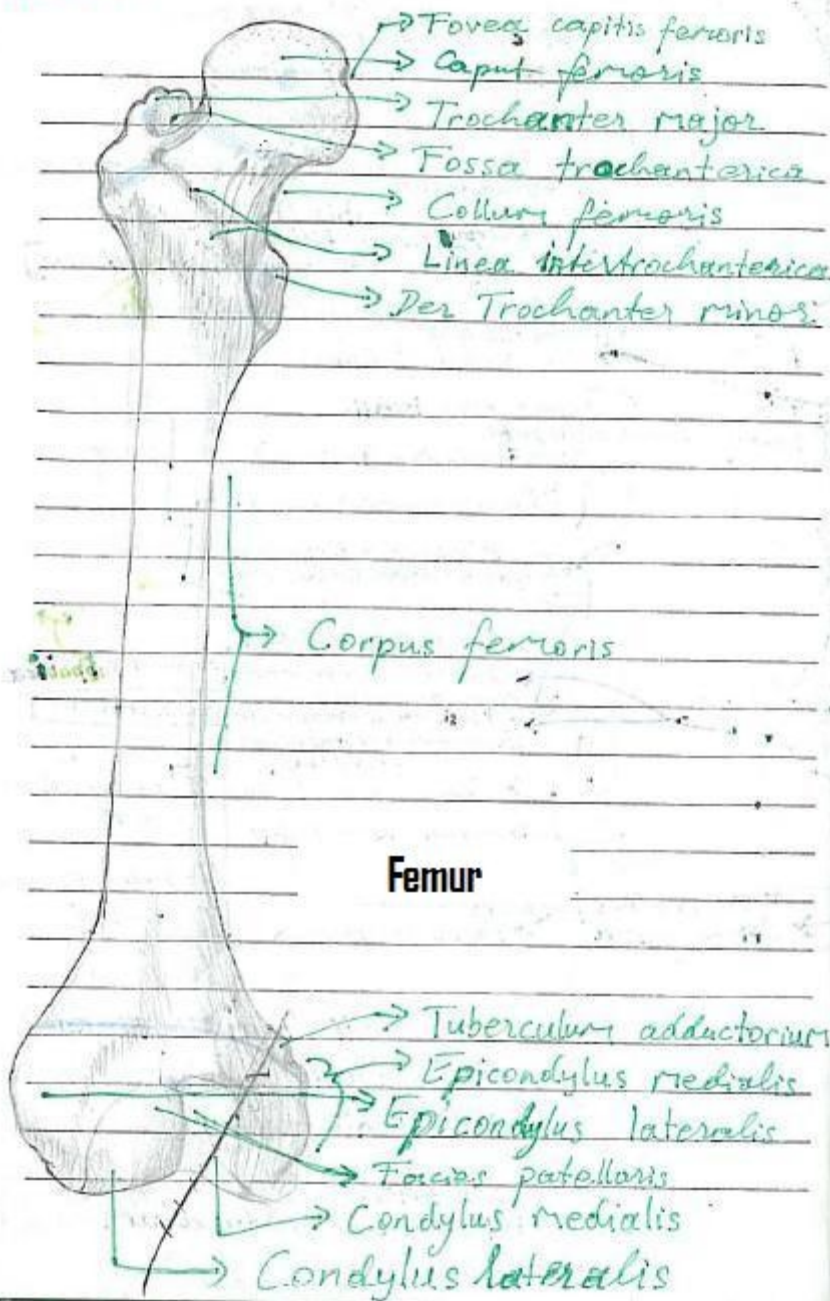

Femur



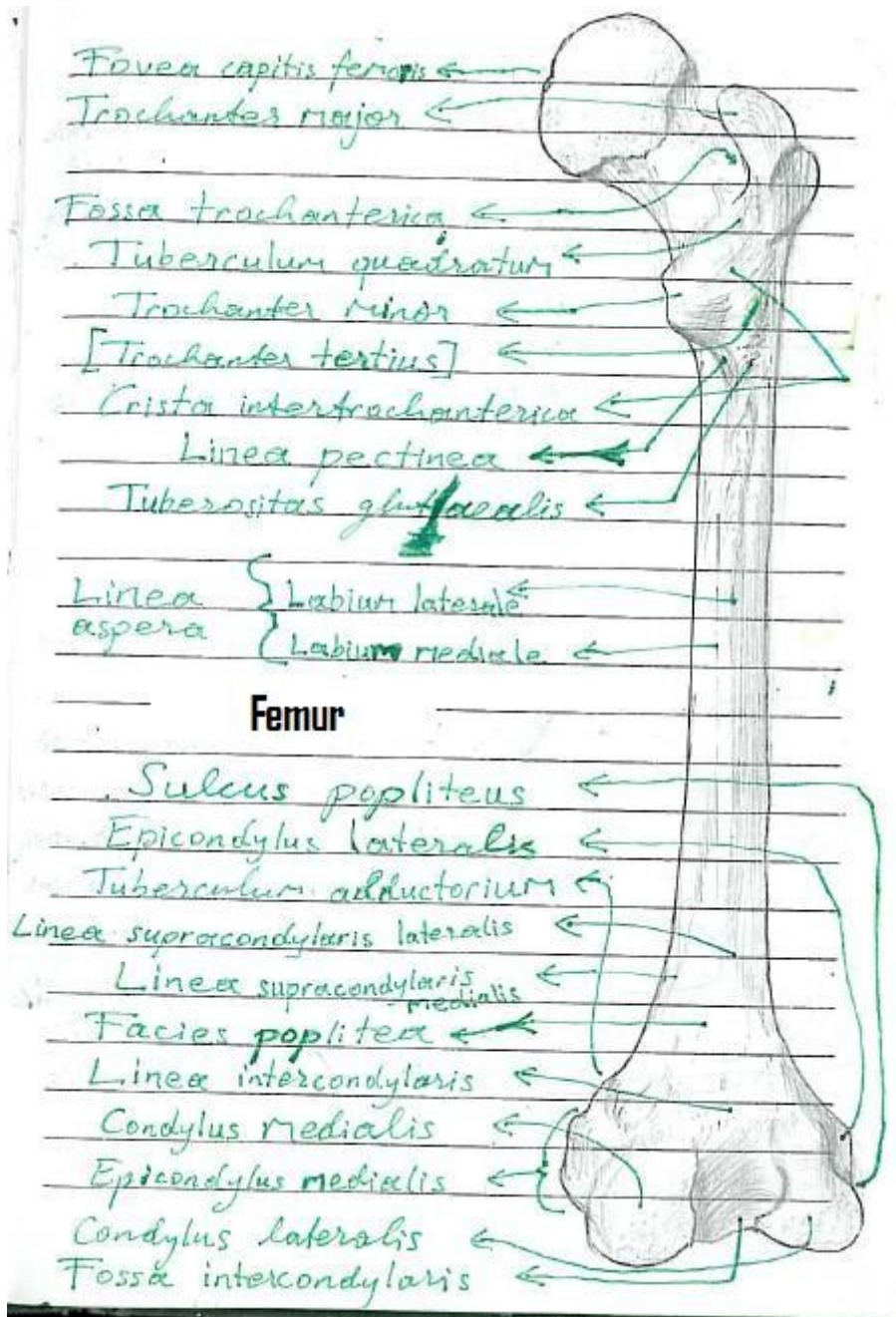

Condylus medialis, condylus lateralis, Fossa intercondylaris, facies patellaris femoris,

Patella (Kniescheibe)

Tibia (Schienbein), Fibula (Wadenbein)

Tibia u. Fibula:



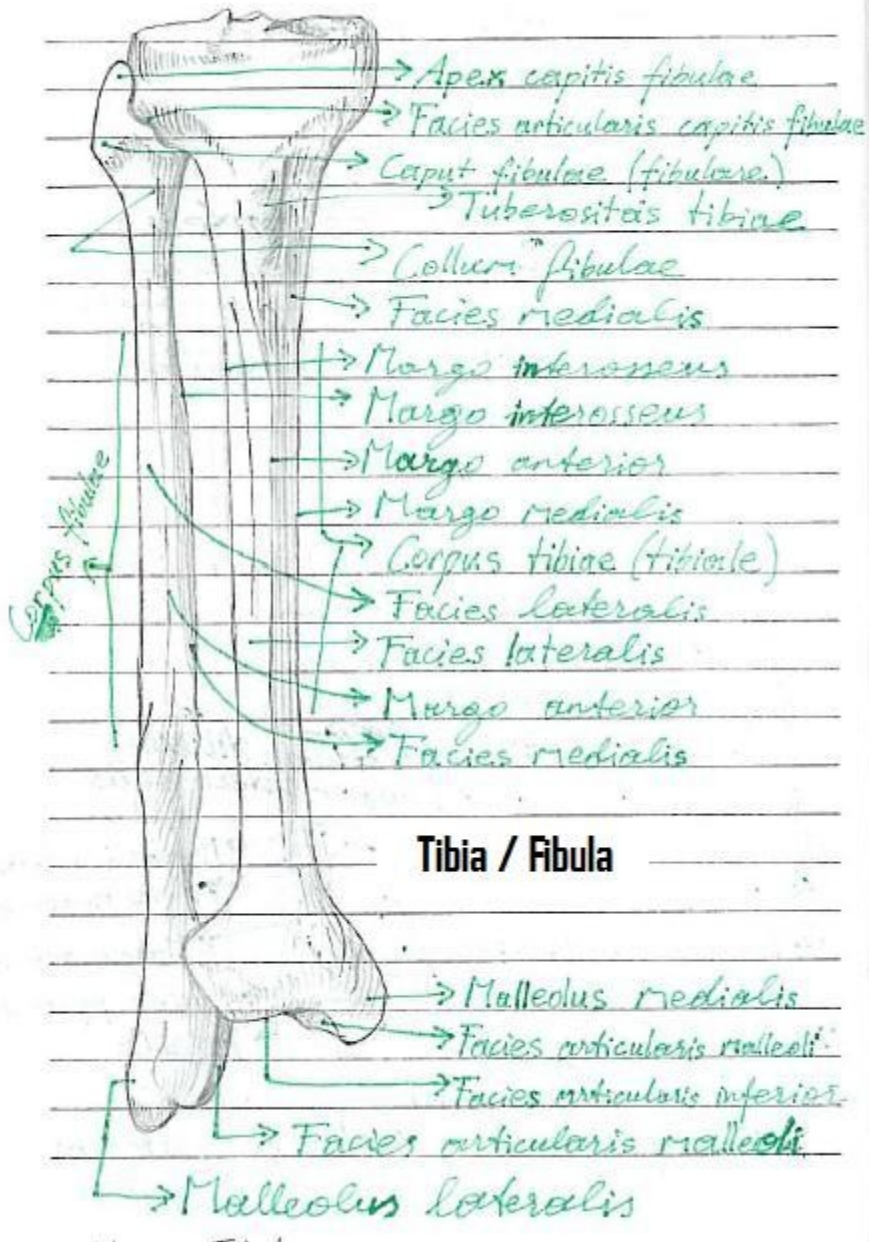

re. Tibia u. Fibula im Querschnitt:



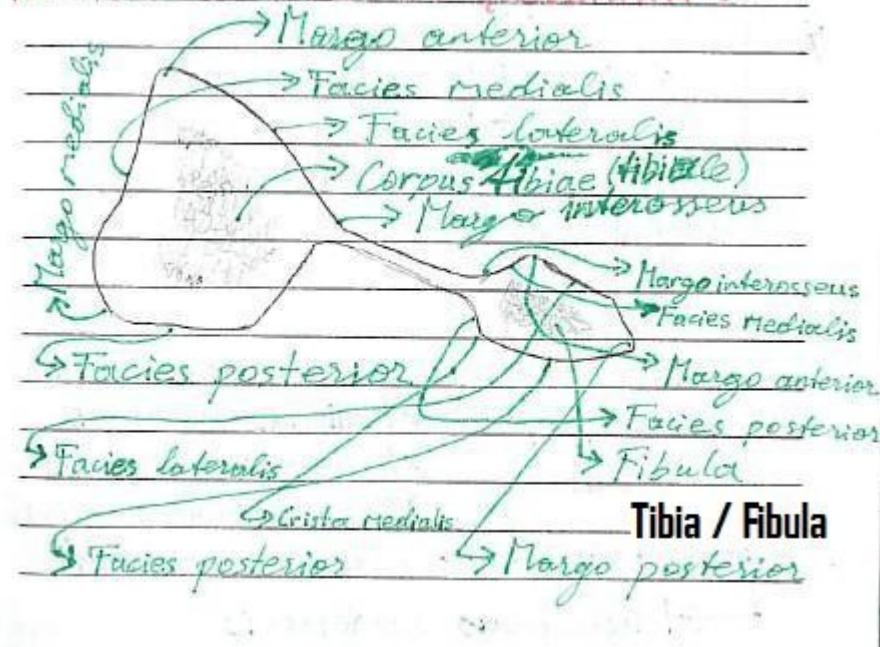

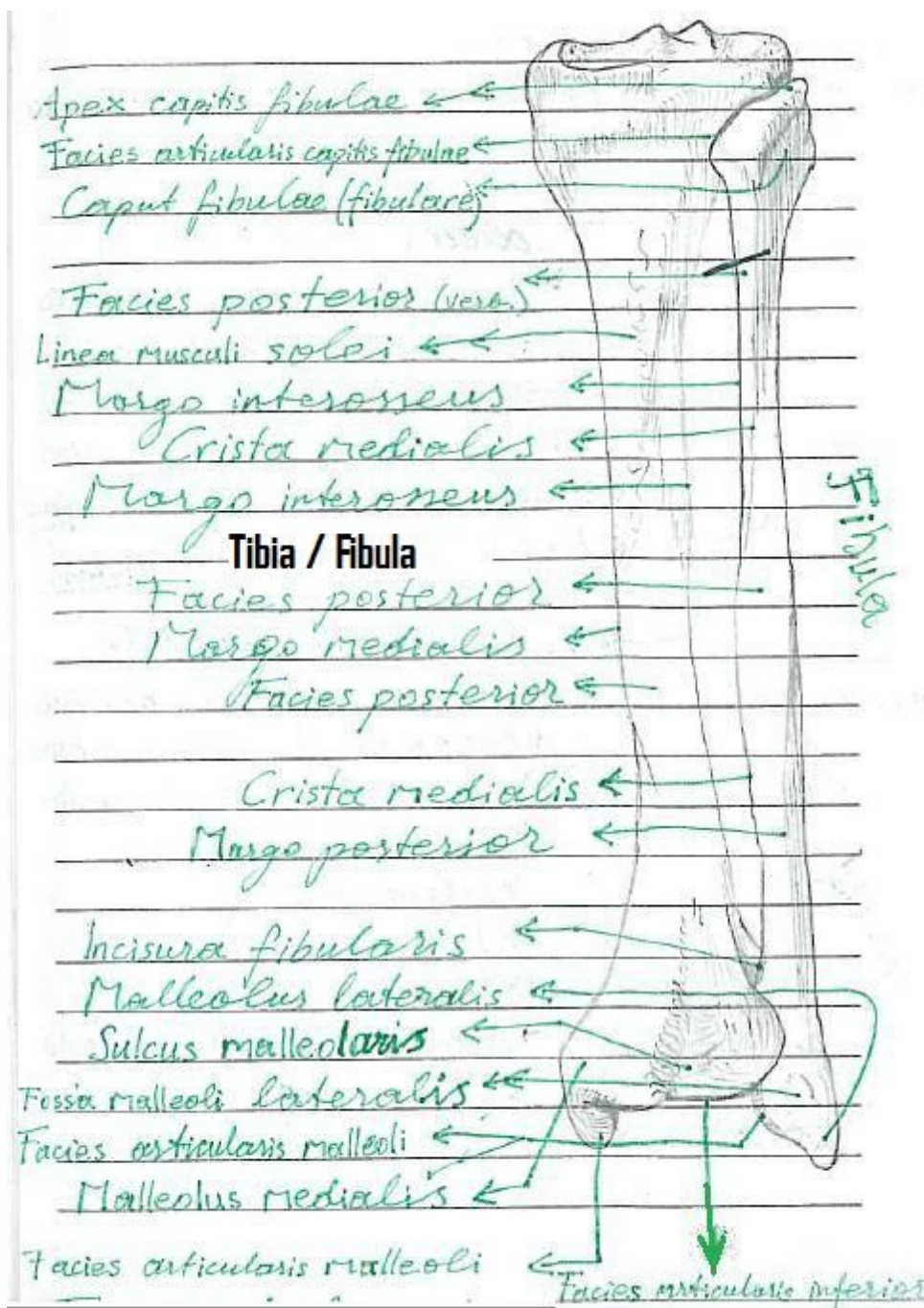

Tibiaplateau, Tuberositas tibiae, Caput fibulae

Talus (Sprungbein)



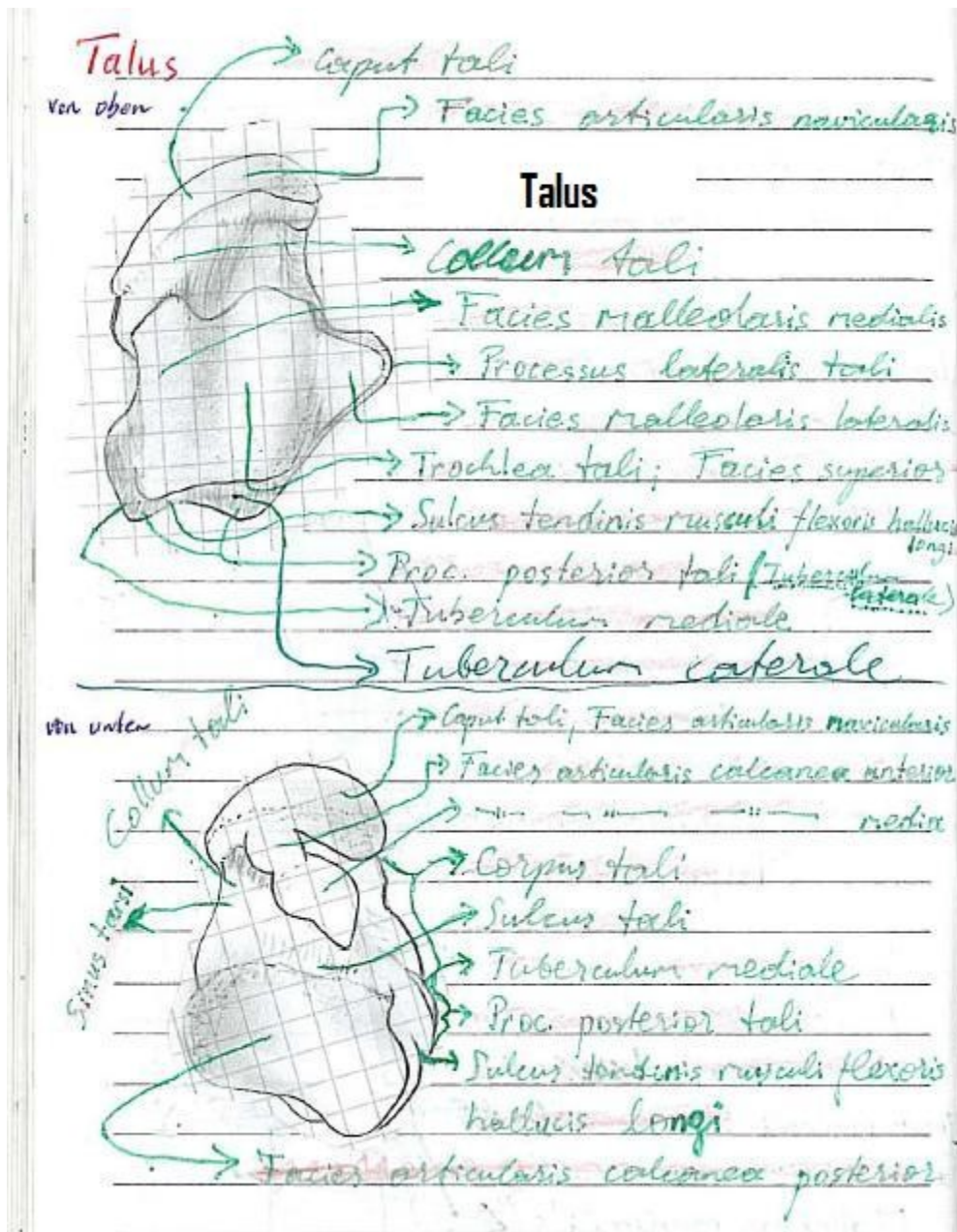

Calcaneus (Fersenbein)

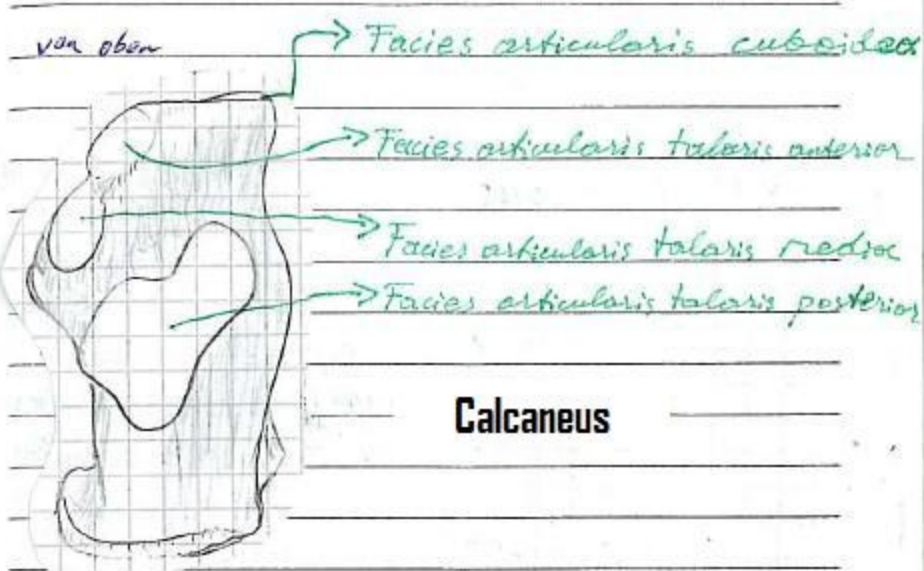

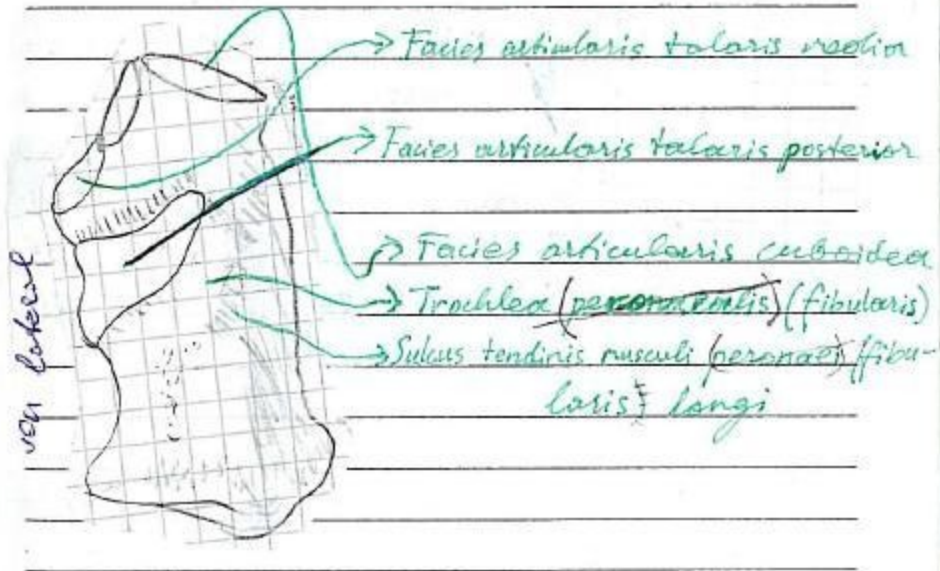

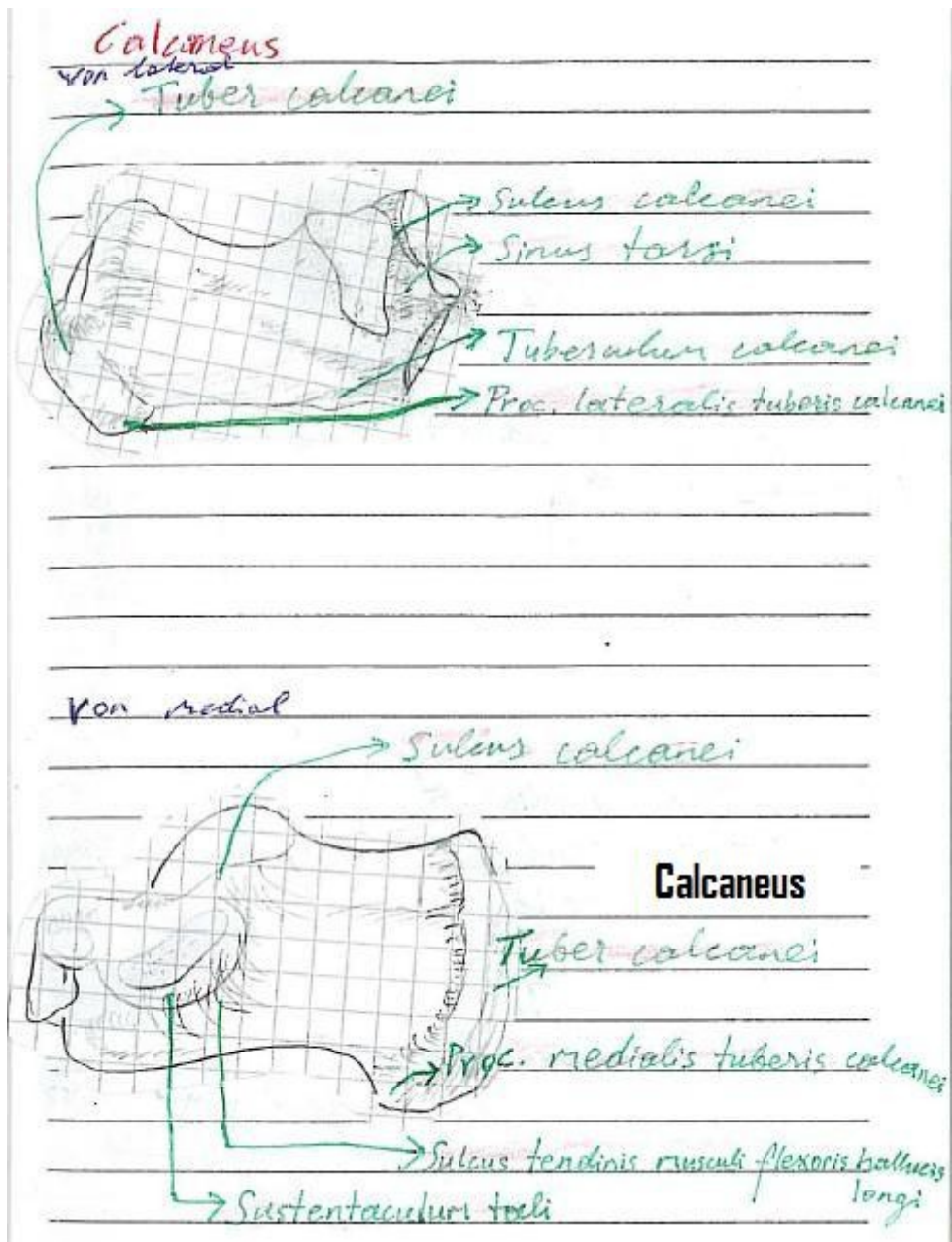

Pes (Fuß)

Von oben:







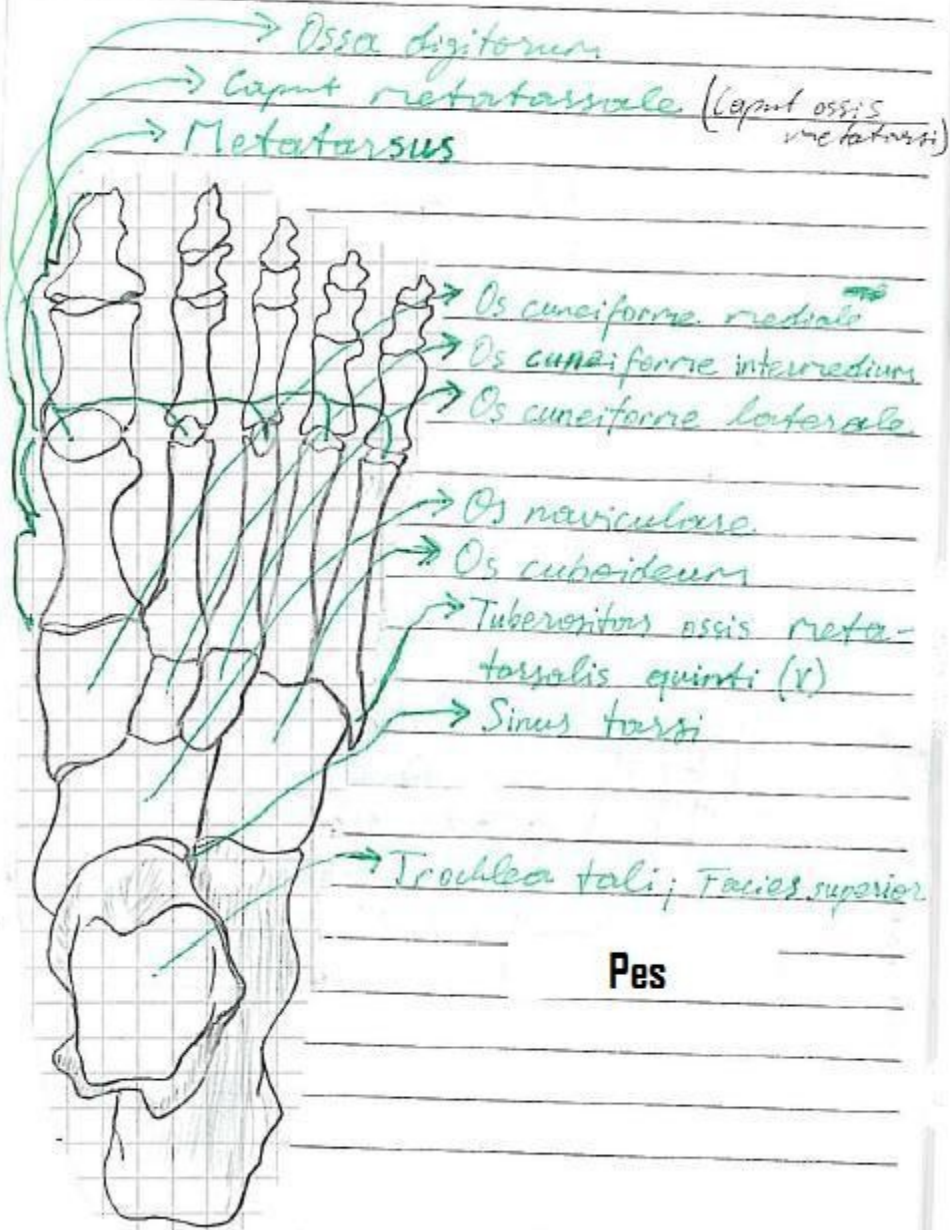

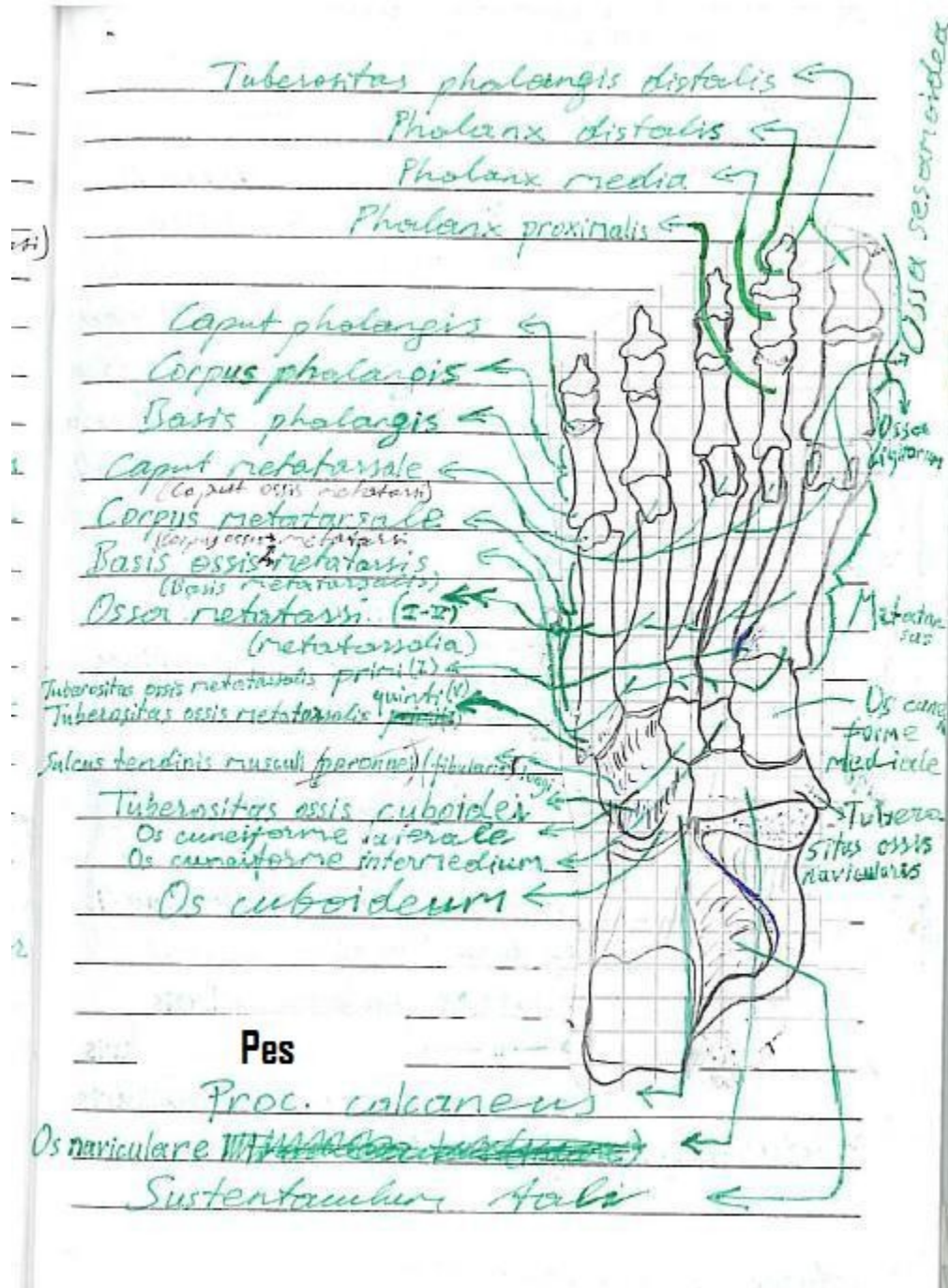

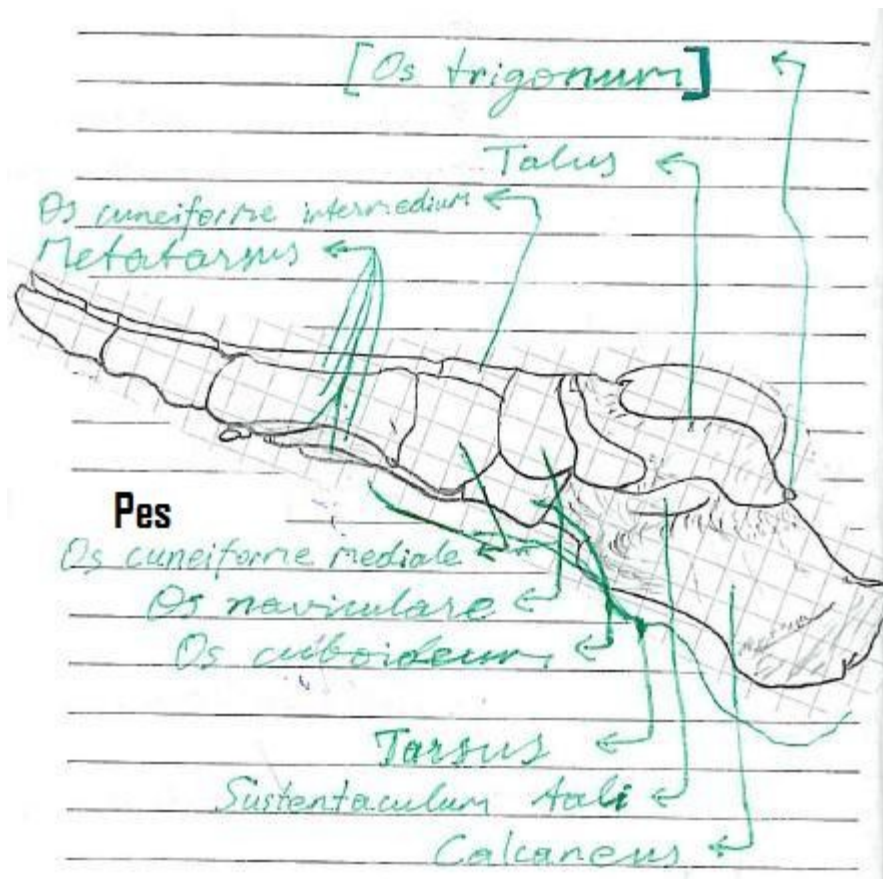

Kahnbein (Pfersenbein), Os naviculare (Kahnbein), Os cuboideum (Würfelbein)

Os cuneiforme mediale, intermedium, laterale (3x Keilbein)

Ossa Metatarsi I-V (5 Mittelfußknochen)

Ossa sesamoidea (2 Sesambeine) am Metatarsophalangealgelenk I

Phalanx proximalis I-V (5 Zehen- bzw. Fingergrundglied)

Phalanx media II-V (4 Zehen- bzw. Fingermitteglied)

Phalanx distalis I-V (5 Zehen- bzw. Fingerendglied)

Referenzen

1) Anatomie-Bücher

2) Internet

Bei Fragen / Feedback bitte E-Mail an abidin.geles@gmail.com
DANKE